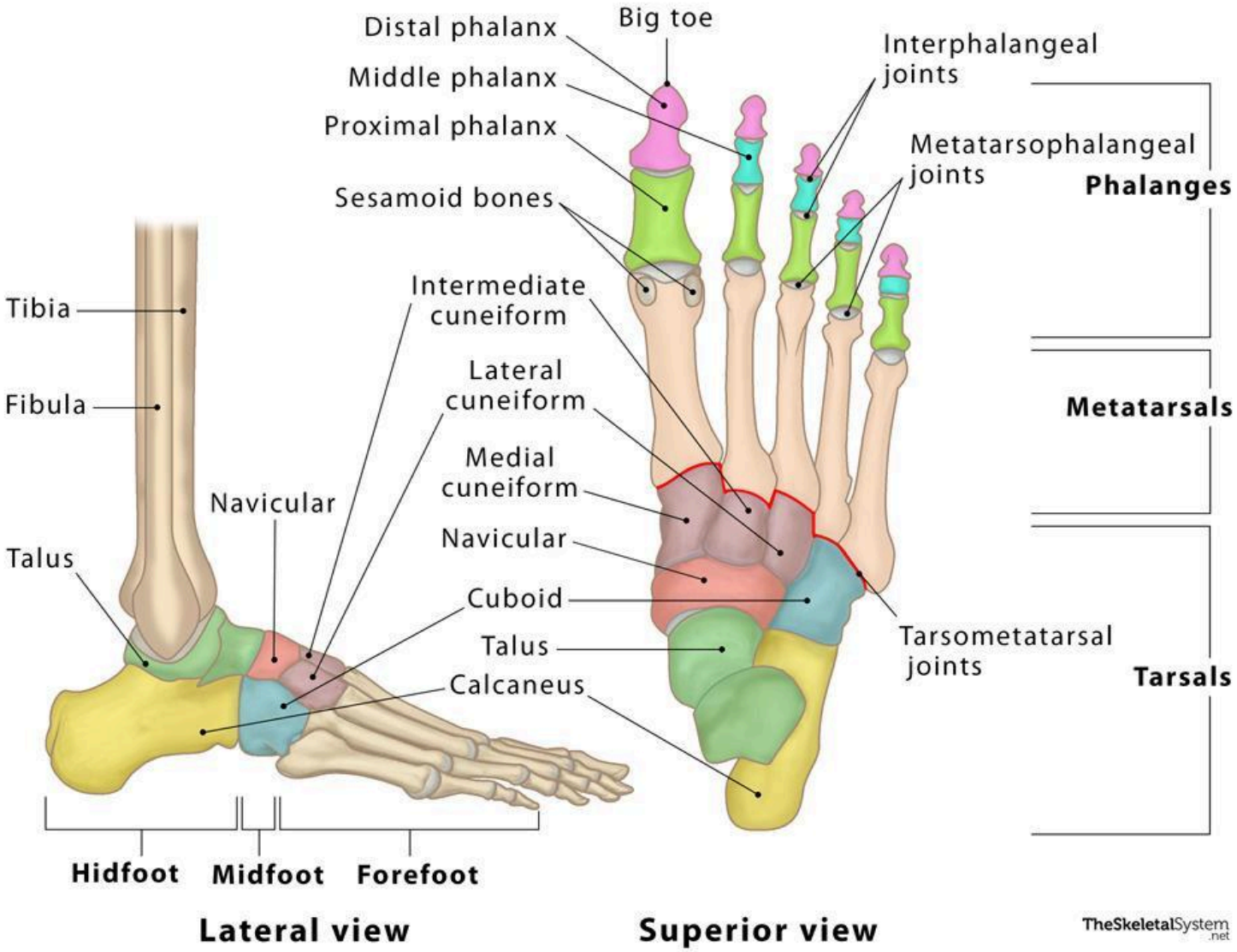
Foot Bones


Distal phalanx
Middle phalanx
Proximal phalanx
Sesamoid bones
Big toe
Interphalangeal joints
Metatarsophalangeal joints
Phalanges
Tibia
Fibula
Talus
Navicular
Intermediate cuneiform
Lateral cuneiform
Medial cuneiform
Navicular
Cuboid
Talus
Calcaneus
Tarsometatarsal joints
Metatarsals
Tarsals
Hidfoot
Midfoot
Forefoot
Lateral view
Superior view
TheSkeletalSystem.net